



embryo child at 22 weeks gestation

intra-uterine fiber optic photo by Lennart Nilsson

See The First Nine Months on [www.RadicalChristianPress.org](http://www.RadicalChristianPress.org)



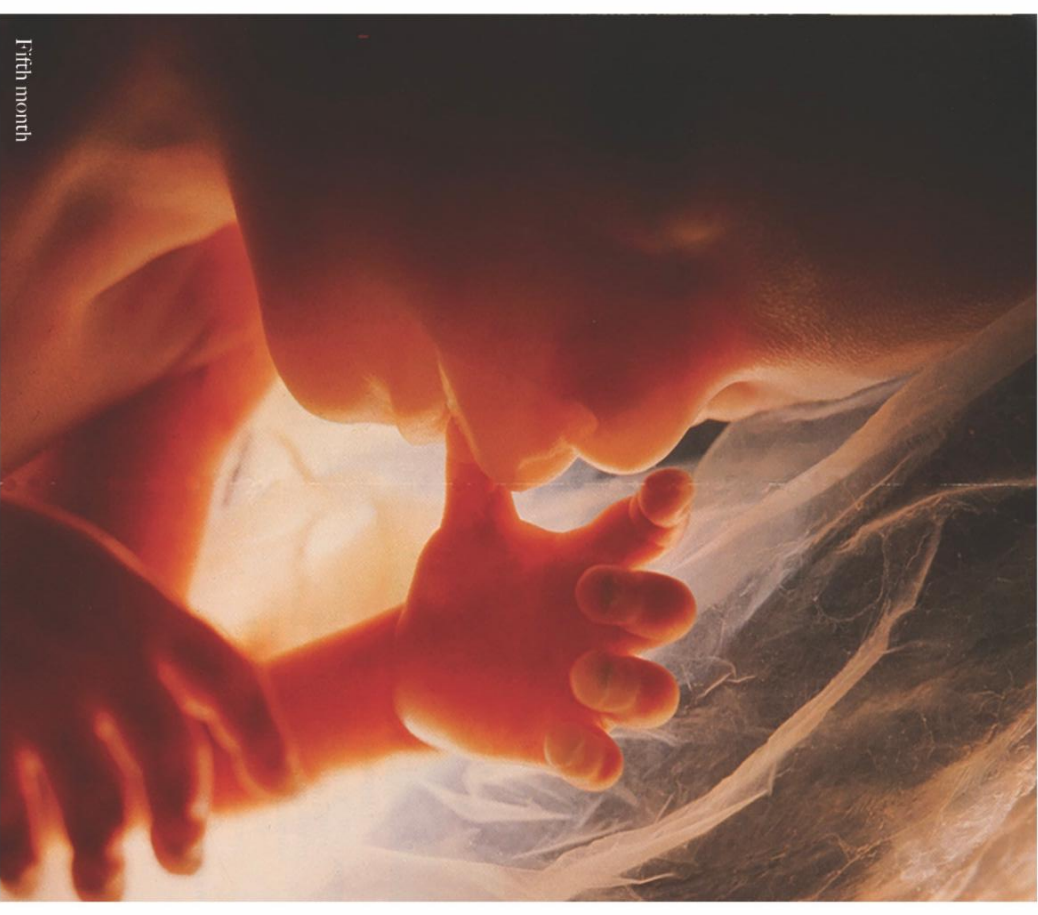

embryo child at 22 weeks gestation

intra-uterine fiber optic photo by Lennart Nilsson

See The First Nine Months on [www.RadicalChristianPress.org](http://www.RadicalChristianPress.org)